

MEDICAL CERTIFICATE
(For Employment)

INSTRUCTIONS

- a. This medical certificate should be accomplished by a licensed government physician.
b. Attach this certificate to original appointment, transfer and reemployment.
c. The results of the following pre-employment medical/physical/psychological examinations must be attached to this form:

- ☐ Blood Test
☐ Urinalysis
☐ Chest X-Ray
☐ Drug Test
☐ Psychological Test
☐ Neuro-Psychiatric Examination (if applicable)

FOR THE PROPOSED APPOINTEE

NAME (Last Name, First Name, Name Extension (if any) and Middle Name)			AGENCY / ADDRESS
ARGUEZA, JR AUGUSTUS BRAVO			PROVINCE OF PANGASINAN
ADDRESS			
PANGAPISAN NORTH / INGAYEN PANGASINAN			
AGE	SEX	CIVIL STATUS	PROPOSED POSITION
24	M	MARRIED	

FOR THE LICENSED GOVERNMENT PHYSICIAN

I hereby certify that I have reviewed and evaluated the attached examination results, personally examined the above named individual and found him/her to be physically and medically ☒ FIT / ☐ UNFIT for employment.			
SIGNATURE over PRINTED NAME OF LICENSED GOVERNMENT PHYSICIAN:		OTHER INFORMATION ABOUT THE PROPOSED APPOINTEE	
SANTANA FERNANDEZ, MD General Practitioner Lic. No. 080618			
AGENCY/Affiliation of Licensed Government Physician:			
Singapore District Hospital			
LICENSE NO.		HEIGHT (M) Bare Foot	WEIGHT (KG) Stripped
080618		160	57
OFFICIAL DESIGNATION		DATE EXAMINED	
Contractual Physician		May 3, 2024	



PROVINCE OF PANGASINAN
LINGAYEN DISTRICT HOSPITAL
2401 Lingayen, Pangasinan
CLINICAL LABORATORY



Name : ARGUEZA, AUGUSTUS JR. Age: 24 Sex: M
Address : PANGAPISAN NORTH, LIYEN Ward: OPD
Requesting Physician: Date: 5/30/2024

BLOOD CHEMISTRY		
TEST	RESULT	NORMAL VALUE
Fasting Blood Sugar (FBS)	5.66	3.60-6.10 mmol/L
75g OGTT : 1st hour		up to 9.99 mmol/L
2nd hour		up to 8.60 mmol/L
Random Blood Sugar (RBS)		up to 8.0 mmol/L
Hemoglobin A1c(HbA1c)		4.0 - 6.0%
Cholesterol	4.54	3.20-5.2 mmol/L
Triglycerides		0.40-2.30 mmol/L
HDL		Male: > 0.9 mmol/L
LDL		Female: > 1.15 mmol/L
Blood Uric Acid(BUA)	0.28	1.69-4.55 mmol/L
Blood Urea Nitrogen (BUN)		Male: 0.22-0.48 mmol/L
Creatinine		Female: 0.15-0.36 mmol/L
SGOT		2.80-7.2 mmol/L
SGPT		Male: 72-127 umol/L
Direct Bilirubin		Female: 58-127umol/L
Indirect Bilirubin		0 - 35 IU/L
Total Bilirubin		6 - 35 IU/L
Chloride		1.7 - 6.8 umol/L
Potassium		3.4 - 12 umol/L
Sodium		5.1 - 19 umol/L
		98 - 107 meq/L
		3.5 - 5.5 meq/L
		135 - 148 meq/L

HANSEL F. MAMADIS, R# 0089848
Medical Techn

SHELDON STEVEN S. AQUINO, MD,FPSP
Pathologist (Lic. No. 0076311)



DEPARTMENT OF HEALTH
NEW WORLD DIAGNOSTICS, INC.
COLUMBIAN PLAZA, AVENIDA RIZAL WEST, POBLACION, LINGAYEN, PANGASINAN
Phone Number 87908888

QL091499
60

DRUG TEST REPORT

CCF No: 202405020010
Name: ARGUEZA, AUGUSTUS JR BRAVO
Birthdate: 10/14/1999 Age: 24 Gender: M

Transaction Date Time: 5/2/2024 2:18:00PM
Report Date Time: 5/2/2024 3:05:54PM

Test Method TEST KIT

Purpose
Government Employment

Requesting Parties
PROVINCIAL GOVERNMENT OF PANGASINAN

Result

Drug/Metabolite	Result	Remarks
METHAMPHETAMINE	NEGATIVE	PASSED
TETRAHYDROCANNABINOL	NEGATIVE	PASSED

Test Conducted By

57 JEMAICA DIMAGUILA SISON
Analyst

Approved By

DR. PAULO GIOVANNI LIWANAG MENDOZA15
Head of Laboratory

Valid Within 12 Month/s from Transaction Date

This is a DOH-DDB IDTOMIS generated report

Patient Name : ARGUEZA, AGUSTUS Jr. BRAVO
Age : 24Y **Gender :** MALE **Date of Birth :** 10-14-1999
Address : APLAYALingayen
Physician : OUTSIDE PHYSICIAN

Transaction No. : LIN240000921840
Laboratory No. | PID : 2400004511 | LIN202405020021
Date & Time Ordered : 05-02-2024 11:52
Date & Time Received : 05-02-2024 13:28
Date & Time Reported : 05-02-2024 13:48

LAB APE

TEST NAME	RESULTS	REFERENCE RANGE
COMPLETE BLOOD COUNT		
Hemoglobin	160	130 - 180 g/L
Hematocrit	0.49	0.42 - 0.52
RBC Count	5.59	4.60 - 6.20 x10 12/L
WBC Count	6.41	5.00 - 10.00 x10 9/L
Platelet Count	299	150 - 400 x10 9/L
DIFFERENTIAL COUNT		
Segmenters	0.51	0.36 - 0.66
Lymphocytes	0.37	0.22 - 0.40
Monocytes	0.06	0.04 - 0.08
Eosinophils	H 0.06	0.01 - 0.04

Laboratory report must be clinically correlated by your attending physician.


PATRICK R. DEOGRACIAS
Lic. No. 0104965

Medical Technologist


DR. PAULO GIOVANNI L. MENDOZA, FPSP
Lic. No. 98131

Pathologist

LAB-APEQRF-001
Rev. No.: 2 January-2021
Page 1 of 2

www.nwdi.com.ph

G/F, Columban Plaza, Poblacion, Lingayen, 2401 Pangasinan | TEL NO.: 8790-8888

This is a system generated report and if issued without any alteration, this does not require a signature.

a healthy world starts here

Successfully completes the

E Q A S
External Quality
Assurance Services

Quality Assessment Program for
CLINICAL LABORATORY
CHEMISTRY | IMMUNOLOGY
HEMATOLOGY



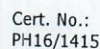

ISO 9001:2015 Certified

Patient Name : ARGUEZA, AGUSTUS Jr. BRAVO

Age : 24Y **Gender** : MALE **Date of Birth** : 10-14-1999

Address : APLAYALingayen

Physician : OUTSIDE PHYSICIAN

Transaction No. : LIN240000921840

Laboratory No. | PID : 2400004511 |
LIN202405020021

Date & Time Ordered : 05-02-2024 11:52

Date & Time Received : 05-02-2024 13:28

Date & Time Reported : 05-02-2024 13:48

CLINICAL MICROSCOPY

ROUTINE URINALYSIS

ROUTINE URINALYSIS	
TEST NAME	RESULT
URINALYSIS	
Color	YELLOW
Transparency	SLIGHTLY TURBID
Specific Gravity	1.015
pH	6
Glucose	NEGATIVE
Ketone	NEGATIVE
Protein	NEGATIVE
Nitrite	NEGATIVE
Bilirubin	NEGATIVE
Urobilinogen	NEGATIVE
Blood	NEGATIVE
Leukocyte Esterase	NEGATIVE
WBC	0-3/HPF
RBC	0-2/HPF
Epithelial Cells	RARE
Mucus Threads	RARE
Amorphous Urates	RARE
Bacteria	RARE
Casts	NONE
Crystals	NONE

Laboratory report must be clinically correlated by your attending physician.

Marie Fransel Kate S. Galla
Lic. No. 0104912

Medical Technologist

LAB-CMQR-001
Rev. No.: 2 January 2021
Page 2 of 2

DR. PAULO GIOVANNI L. MENDOZA, FPSP
Lic. No. 98131

Pathologist

www.nwdi.com.ph

G/F, Columban Plaza, Poblacion, Lingayen, 2401 Pangasinan | TEL NO.: 8790-8888

This is a system generated report and if issued without any alteration, this does not require a signature.



NEW WORLD DIAGNOSTICS



Cert. No.:
PH16/1415

Patient Name : ARGUEZA, AGUSTUS BRAVO

File No. : 20240502CR0135

Age : 24 Y Gender: MALE

Date of Birth : 10/14/1999

Date Performed : 05/02/2024

Physician : DRA. ATHENA ANIN

Date & Time Validated : 05/02/2024 15:26 PM

X-RAY RESULT

CHEST X-RAY (PA VIEW):

No active parenchymal infiltrates.

Heart is not enlarged.

Diaphragm and sulci are intact.

Visualized osseous structures are unremarkable.

IMPRESSION:

UNREMARKABLE CHEST X-RAY.


DELFA MAE ELEFANIA SALES
Radiologic Technologist


ROBERT LEE M. ANTAY, MD, FPCR
Radiologist

205 D. Tuazon St., Quezon City; Tel. No +632 8790-8888, +632 7901-8888, +63 917 7065706

This is a system generated report and if issued without any alteration, this does not require a signature.

Note: The above mentioned report is a subjective medical opinion only based on the objective radiographic findings, and should be correlated with the clinical, biochemical, microbiological and other parameters before it can be used as a basis for management.

Rev. No.: 3 February-2023